



Case Report

A rare cause of subcutaneous emphysema with pneumomediastinum and pneumoperitoneum in a young adult: Paraquat poisoning

Sivaselvi. C¹, Pratap Upadhyaya^{1,*}, Akshaya Moorthy¹, Balamurugan. N¹, Manju. R¹, Jayabharathi. B¹

¹Dept. of Pulmonary Medicine, Jawaharlal Institute of Postgraduate Medical Education & Research (JIPMER), Pondicherry, India



ARTICLE INFO

Article history:

Received 03-02-2022

Accepted 30-03-2022

Available online 04-04-2022

Keywords:

Intoxication

Paraquat

Pneumomediastinum

Pneumothorax

Subcutaneous emphysema

ABSTRACT

Paraquat is a rapid-acting herbicide widely used in many parts of the world. Although it is considered safe when exposed to the body surface, ingestion of this substance is highly fatal. Organ damage is caused by the production of free radicals and the depletion of nicotinamide adenine dinucleotide phosphate (NADPH). Multiple organs are involved in the damage, particularly organs requiring high blood flow like lungs, heart, kidneys, and liver. There is no proven effective antidote for the poisoning, and it is nearly 100% fatal. Here, we report an 18 years old young male presenting with pneumo-mediastinum, subcutaneous emphysema with pneumo-peritoneum after paraquat ingestion, which is a rare presentation of paraquat poisoning.

This is an Open Access (OA) journal, and articles are distributed under the terms of the [Creative Commons Attribution-NonCommercial-ShareAlike 4.0 License](https://creativecommons.org/licenses/by-nc-sa/4.0/), which allows others to remix, tweak, and build upon the work non-commercially, as long as appropriate credit is given and the new creations are licensed under the identical terms.

For reprints contact: reprint@ipinnovative.com

1. Introduction

Paraquat is a highly corrosive, green liquid with a strong odour. It is a commonly used herbicide because of its low cost. It is not absorbed through intact skin or by inhalation. Absorption through the gut is rapid. After absorption, it enters the systemic circulation and causes multi-organ damage.¹ In the lung, the most common manifestation is pulmonary fibrosis. Other rare manifestations are pneumomediastinum and pneumothorax, which are abnormal accumulation of air in the mediastinum and pleura, respectively.² Among various poisoning, paraquat has higher mortality, and it accounts for 13% of all-cause death related to poisoning.³ Here, we describe a suicidal paraquat poisoning case with multi-organ involvement presenting initially as subcutaneous emphysema, pneumomediastinum, and pneumoperitoneum with acute respiratory failure.

* Corresponding author.

E-mail address: drpratapujipmer@gmail.com (P. Upadhyaya).

2. Case Summary

An 18-year-old male, student presented with acute onset difficulty in breathing with neck and facial swelling for one day. Breathlessness was sudden in onset, not associated with wheeze, and with no postural or diurnal variation. He had a history of intermittent fever, nausea, and vomiting for three days. He had no history of trauma, insect bite, reduced urine output, bilateral leg swelling or physical exertion. On examination, the patient was tachypnoeic, drowsy, oriented to time, place, and person. Facial puffiness and neck bulging were noted on inspection. He had extensive subcutaneous emphysema on palpation from the scalp to the abdomen.

He had room air saturation of 90% and maintained 95% saturation at FiO₂ of 30%. He had a blood pressure of 110/70 mm of Hg and a pulse rate of about 95/min. Arterial blood gas analysis suggested type 2 respiratory failure (PH-7.14, PCO₂-87.9 mmHg, PO₂-50 mmHg, HCO₃-24 mEq/L). Chest auscultation revealed fine bilateral crepitation with decreased intensity on the right side. Ultrasound thorax showed absent lung sliding on the

right side. Hence, pneumothorax was suspected and an emergency tube thoracostomy was done on the right 4th intercostal space in the mid-axillary line, after which his room air saturation improved to 93%. The patient was intubated and kept on a mechanical ventilator in pressure control mode to protect the airway.

Post-intubation, patient arterial blood gas analysis was showed: PH-7.42, PCO₂-36 mmHg, PO₂-57mmHg, HCO₃-24 mEq/L. Chest X-ray antero-posterior view was suggestive of extensive subcutaneous emphysema along with pneumo-mediastinum (Figure 1a). High-Resolution Computed tomography (HRCT) thorax showed gross subcutaneous emphysema extending into myofascial planes of the neck, face, chest wall and upper abdomen, gross pneumo-mediastinum and pneumo-pericardium with mild bilateral pneumothorax. Air foci were also seen in bilateral lungs along the bronchial tree, suggestive of pulmonary interstitial emphysema and limited sections of the upper abdomen shows subdiaphragmatic air foci, suggestive of pneumo-peritoneum with right side intercostal tube in situ (Figure 2 a and b). Hence, the left side tube thoracostomy was also done in view of persistent pneumomediastinum. Oral contrast computed tomography of the abdomen with thorax was done to rule out oesophageal rupture, which was normal. The patient was weaned and extubated to improve conscious and subcutaneous emphysema after two days.

Even after all the investigations, the causes of the above signs and symptoms were unknown. Hence, the patient inquired about the previous history, revealing paraquat consumption two days before symptom onset. Hence diagnosis was made. However, oral decontamination and treatment for paraquat poisoning were not given because of unconfirmed diagnoses. A urine dithionite test confirmed paraquat poisoning, which was positive. Laboratory data on admission showed Haemoglobin (Hb)-15.3g/dl, total white blood cell (WBC) - 14×10^9 cells (neutrophils 90%, lymphocytes 3.5%, monocytes 6% and eosinophils 0.1%). Over the hospital stay, the total count increased up to 45×10^9 cells, and it was neutrophil predominant (neutrophils 90%, lymphocytes 5.1%, monocytes 4.7% and eosinophils 0.1%). Blood culture showed *Serratia marcescens* growth, and he was started on an oral minocycline tablet. Creatinine kinase and creatinine kinase MB were 992 IU/litre and 33 IU/litre. Amylase (939 IU/litre) and Lipase (1539IU/litre) were also high. Total bilirubin increased progressively. (Table 1).

The patient developed respiratory distress with worsening in room air saturation after two days of extubation. Hence, the patient was re-intubated. The patient was treated with N Acetylcysteine, antibiotics and adequate supportive measures. Methylprednisolone and cyclophosphamide, which are considered to prevent pulmonary fibrosis, were not started given inadequate evidence as the patient was on the fourth day of the

poisoning. Subcutaneous emphysema, pneumothorax and pneumo-mediastinum resolved over the hospital stay. Hence, intercostal tube drainage was removed. However, the patient developed acute respiratory distress syndrome (Figure 1b) and expired on the 17th day of poison intake. Written informed consent was obtained from the patients parents for publication of the case details and images.

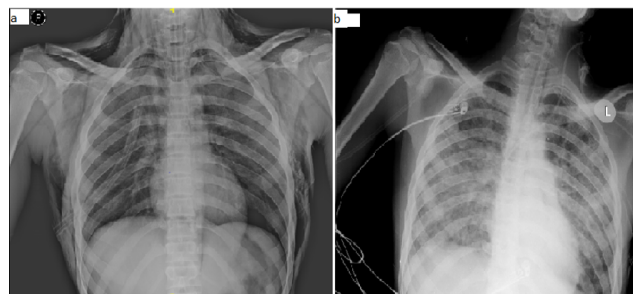

Fig. 1: a: Chest X-ray antero-posterior view showed bilateral subcutaneous emphysema with pneumomediastinum; b: Chest X-ray showed resolution of subcutaneous emphysema with bilateral non homogenous opacity.



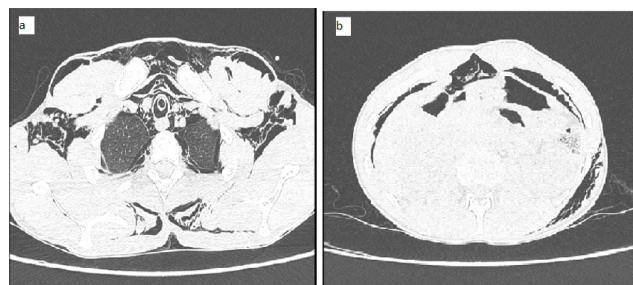

Fig. 2: a: High-Resolution Computed tomography (HRCT) Thorax showed gross subcutaneous emphysema with pneumomediastinum with bilateral pneumothorax; b: Computed tomography abdomen showed in subdiaphragmatic air collection suggestive of pneumoperitoneum.

3. Discussion

Paraquat is a highly corrosive substance used in agriculture as a pesticide. In South Asia, mainly in India, the most common poisoning is paraquat poison. The typical route of poisoning is swallowing.⁴ After ingestion, it will distribute to other tissue and achieve maximum tissue level within six hours. Local and systemic side effects of paraquat poisoning are due to superoxide radicals, nitrate radicals and other reactive oxygen species.⁵ In humans, the lethal dose of paraquat is 30 mg/kg, corresponding to 8-10 mL of the 24% solution.⁶ It does not undergo significant metabolism and is eliminated mainly by the kidneys. So, the ingested paraquat will appear in urine within 24 hours. Nevertheless, renal function is impaired in severe paraquat poisoning, leading

Table 1: Renal function and Liver function test of the patient during hospital stay

Parameters	4/1/22	6/1/22	8/1/22	11/1/22	13/1/22	15/1/22	18/1/22	20/1/22
Urea	162	152	134	54	41	56	39	50
Creatinine	5.14	3.96	2.58	1.15	0.99	1.11	0.77	0.81
Total bilirubin	9.06	8.02	10.48	15.69	22.28	32.57	27.39	25.79
Direct bilirubin	5.88	5.34	6.28	9.68	12.30	22.70	13.81	13.72
AST (Aspartate aminotransferase)	261	275	124	230	173	148	93	55
ALT (Alanine transaminase)	289	292	222	247	237	241	206	126
Alkaline phosphatase	328	415	357	352	363	382	647	543

to slower elimination.⁷

In the lung, paraquat enters into type 1 and 2 alveolar epithelial cells by active transport and releasing reactive oxygen species, damaging the cell membrane. As the lung concentration is 10-20 times greater than the plasma, the lung is most commonly affected, leading to pulmonary fibrosis.⁸ Reactive oxygen species produced by paraquat metabolism lead to hepatotoxicity and nephrotoxicity. Death in paraquat poisoning is mainly due to lung injury. In 1990, Daisley and Barton described the first presentation of spontaneous pneumothorax, subcutaneous emphysema and pneumomediastinum due to paraquat poisoning.⁹ The reasons for this presentation may be attributed to the corrosive effect of paraquat leading to oesophageal erosion and perforation or due to air leakage from the injured alveoli. Paraquat poisoning destroys the type 2 pneumocytes leading to a rise in surface tension, secondary atelectasis, sub-pleural bleb formation and rupture, producing pneumothorax and emphysema. Air travels along the vascular sheath and connective tissue plane, leading to pneumomediastinum. The presence of pneumothorax and pneumo-mediastinum are specific determinators of increased mortality in paraquat poisoning.²

Symptoms and signs usually manifest within 12 hours of paraquat ingestion. Diagnosis is usually clear from history but challenging to differentiate from unknown agricultural poisoning. A urine dithionite test can be used for confirmation of paraquat poisoning in this situation. Gastrointestinal decontamination is recommended to limit systemic exposure when the diagnosis is made.¹⁰ Other procedures like hemoperfusion or haemodialysis followed by continuous hemodiafiltration may be beneficial if started within four hours of ingestion.¹⁰ There is no proven antidote for paraquat poisoning to date. Oxygen therapy aggravates lung injury. Hence oxygen should be avoided or used minimally according to the requirement.¹¹ N-Acetylcysteine, antioxidants (Vitamin E, C) and paraquat antibodies were beneficial in paraquat poisoning.¹¹ In moderate to severe paraquat poisoning, corticosteroids and cyclophosphamide can be used to prevent inflammation and pulmonary fibrosis.¹² In case of acute renal failure, the patient should undergo haemodialysis. Lung transplantation can be used in paraquat poisoning, but the evidence is

lacking.¹³

4. Conclusions

Spontaneous pneumo-mediastinum, subcutaneous emphysema and pneumo-mediastinum are rarely seen in paraquat poisoning but are associated with a high mortality index. When pneumo-mediastinum is present without recognized causes, paraquat poisoning should be considered a differential diagnosis even if there is no clear history of intentional poison intake. Early general measures for poisoning should be considered, as full recovery is possible even though it is associated with a grave prognosis.

5. Acknowledgement

The authors would like to acknowledge the services rendered by Dr. Zeenathalam Nadaf, Dr. Karthik, Dr. Jayapritha in patient care and management.

6. Conflicts of Interest

The author declares no potential conflicts of interest with respect to research, authorship, and/or publication of this article.

7. Source of Funding

None.

References

1. Samsamshariat S, Vedaie A, Jahangiri S, Gavarti MB, Sami R, Taheri A, et al. Report of a Case of Paraquat Poisoning and Mediastinal Involvement. *Adv Biomed Res.* 2021;10. doi:10.4103/abr.abr_95_20.
2. Sahoo D, Kar N, Devi S, Dey A, Das DS. A Case of Paraquat Poisoning Presenting With Spontaneous Pneumothorax and Pneumomediastinum. *Cureus.* 2020;12(12):e11943. doi:10.7759/cureus.11943.
3. Klein-Schwartz W, Smith GS. Agricultural and horticultural chemical poisonings: mortality and morbidity in the United States. *Ann Emerg Med.* 1997;29(2):232–8. doi:10.1016/s0196-0644(97)70274-9.
4. Senarathna L, Eddleston M, Wilks MF, Woollen BH, Tomenson JA, Roberts DM, et al. Prediction of outcome after paraquat poisoning by measurement of the plasma paraquat concentration. *QJM.* 2009;102(4):251–9.
5. Gupta N, Chugh A, Kanwar BS, Lamba BM. A case report of paraquat poisoning. *J Indian Acad Clin Med.* 2022;19(3):210–1.
6. Yang CJ, Lin JL, Lin-Tan D, Weng C, Hsu CW, Lee SY. Spectrum of toxic hepatitis following intentional paraquat ingestion: analysis of

- 187 cases. *Liver Int.* 2012;32(9):1400–6.
7. Wunnapak K, Mohammed F, Gawarammana I, Liu X, Verbeeck RK, Buckley NA, et al. Prediction of paraquat exposure and toxicity in clinically ill poisoned patients: a model based approach. *Br J Clin Pharmacol.* 2014;78(4):855–66.
 8. Honoré P, Hantson P, Fauville JP, Peeters A, Manieu P, Paraquat, et al. State of the art. *Acta Clin Belg.* 1994;49(5):220–8.
 9. Daisley H, Barton EN. Spontaneous pneumothorax in acute paraquat toxicity. *West Indian Med J.* 1990;39(3):180–5.
 10. Hayes' Handbook of Pesticide Toxicology - 3rd Edition [Internet]. Available from URL:- <https://www.elsevier.com/books/hayes-handbook-of-pesticide-toxicology/krieger/978-0-08-092201-0>. [Last accessed 2022 on Feb 5].
 11. Saravu K, Sekhar S, Pai A, Barkur AS, Rajesh V, Earla J, et al. A deadly poison: Report of a case and review. *Indian J Crit Care Med.* 2013;17(3):182–4. doi:10.4103/0972-5229.117074.
 12. Sittipunt C. Paraquat poisoning. *Respir Care.* 2005;50(3):383–5.
 13. Lin JL, Wei MC, Liu YC. Pulse therapy with cyclophosphamide and methylprednisolone in patients with moderate to severe paraquat poisoning: a preliminary report. *Thorax.* 1996;51(7):661–3.

Author biography

Sivaselvi. C, Junior Resident

Pratap Upadhya, Assistant Professor

Akshaya Moorthy, Senior Resident

Balamurugan. N, Assistant Professor

Manju. R, Additional Professor

Jayabharathi. B, Junior Resident

Cite this article: Sivaselvi. C, Upadhya P, Moorthy A, Balamurugan. N, Manju. R, Jayabharathi. B. A rare cause of subcutaneous emphysema with pneumomediastinum and pneumoperitoneum in a young adult: Paraquat poisoning. *IP Indian J Immunol Respir Med* 2022;7(1):39–42.